Supplementary Figures

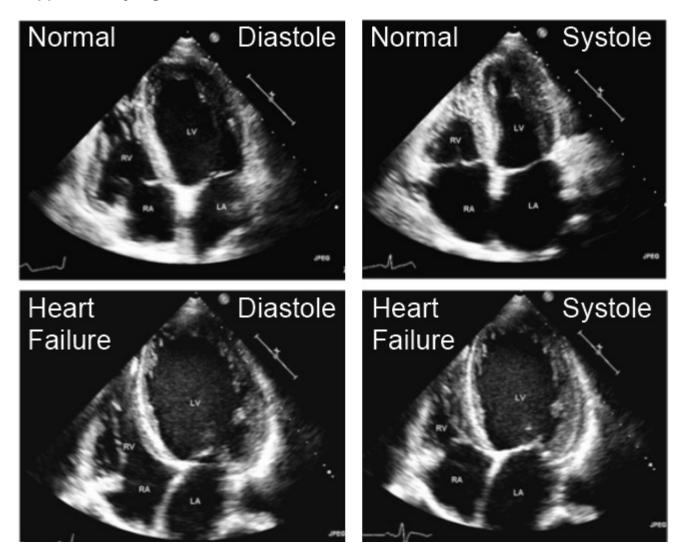

Supplementary Figure 1. Echocardiography of doxorubicin-induced cardiomyopathy. A representative echocardiogram from a normal subject (upper panels) at systole (right) and diastole (left) compared to a woman with doxorubicin-induced cardiomyopathy (lower panels). Note the marked enlargement of the left ventricle (arrow). The simultaneous ECG tracing is shown in the lower left of each panel.